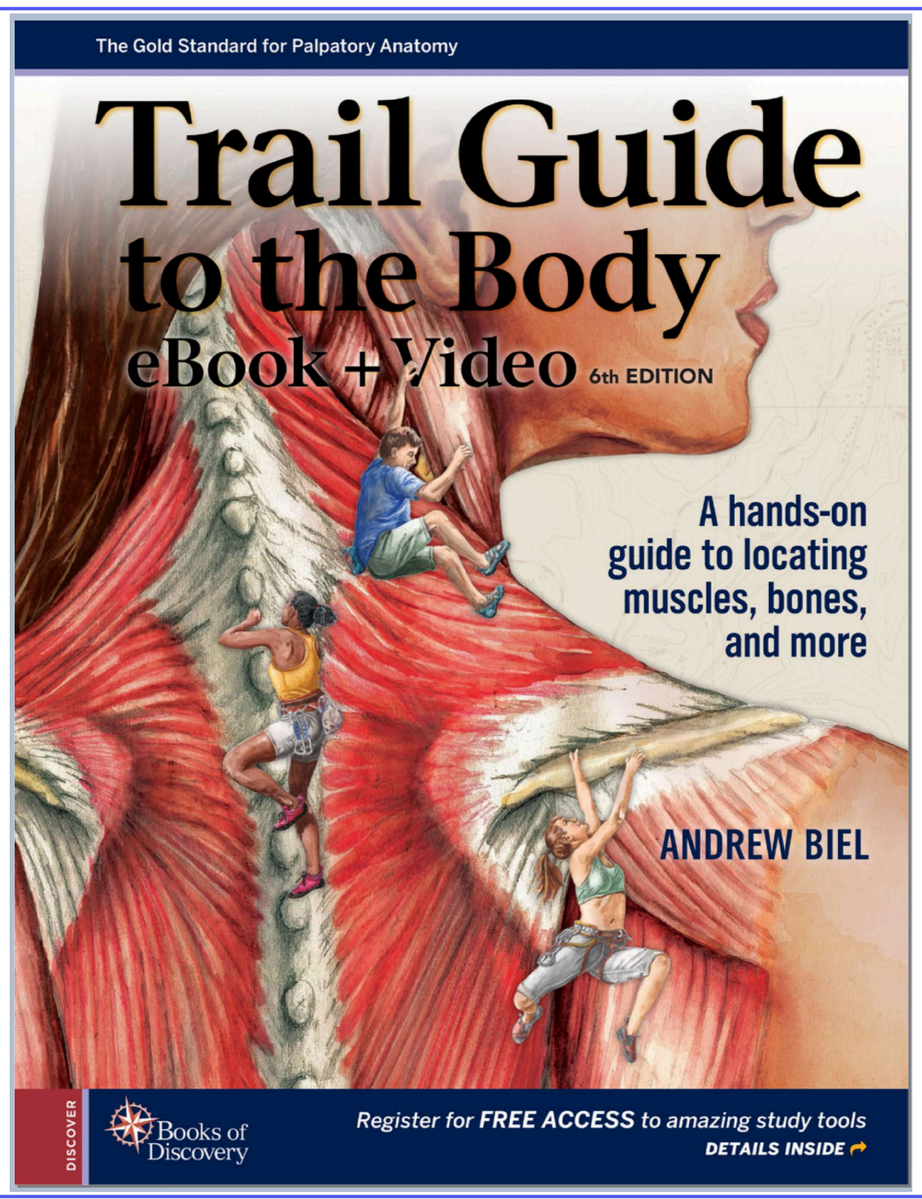


ebookbig.com

or scan the QR code to access the digital study portal.

Since 1997, the mission of **Books of Discovery** has been to bring health care providers around the world the very best learning tools for anatomy, palpation, kinesiology, physiology, and pathology. It is always gratifying to know that a high school athlete in Florida, a first-time mother in Vancouver, or a journeyman bricklayer in Liverpool has received quality care from a practitioner who has benefited from our products.

We believe clear and practical information about the human body should be available to everyone—student, practitioner, patient, and layperson. It is, after all, where we live, and a better understanding can only strengthen how we move, think, and feel. This belief inspires us to serve individuals and schools all across the globe each and every day. Best wishes and happy trails.

Andrew Biel, Founder
Books of Discovery

Books of Discovery's products are manufactured with soy-based ink, and we strive to produce books in an environmentally friendly and socially responsible manner. Since 1997 we have donated more than $100,000 to reforestation and conservation projects.



Trail Guide to the Body


A Hands-On Guide to Locating Muscles, Bones, and More

Sixth Edition

Andrew Biel

Illustrations by Robin Dorn



Sixth Edition

Copyright © 1997, 2001, 2005, 2010, 2014, 2019 text, illustrations by Books of Discovery.
All rights reserved. No part of this book may be reproduced in any form, or by any electronic, mechanical or other means, without prior permission in writing from the publisher.

Books of Discovery
2539 Spruce St., Boulder, CO 80302 USA
booksofdiscovery.com
800.775.9227

Printed in South Korea by Four Colour Print Group, Louisville, KY.

ISBN: 978-0-9982663-0-5
Library of Congress Control Number: 2019932569

15 14 13 12 11 10 9 8 7 6 5 4 3 2 1

Design and composition: Jessica Xavier, Planet X Design
Colorist: Dana Ecklund

Grateful acknowledgment is made to reprint an excerpt from:

The Magic Mountain by Thomas Mann
Copyright 1927. Used by permission of Random House, Inc., Alfred Knopf, Inc., Publisher

Excerpt from "Little Gidding" in *Four Quartets*, copyright 1942 by T.S. Eliot and renewed 1970 by Esme Valerie Eliot, reprinted by permission of Houghton Mifflin Harcourt Publishing Company

Author photo by Ross Pruden

Disclaimer

The purpose of Books of Discovery's products is to provide information for hands-on therapists on the subject of palpatory anatomy. This book does not offer medical advice to the reader and is not intended as a replacement for appropriate health care and treatment. For such advice, readers should consult a licensed physician.

Contents

Acknowledgments *xi*
Preface *xiii*

Introduction—Tour Guide Tips 1

How to Use This Book. 2
Key. 3
Palpation Hints 4
Making Contact 4
Working Hard vs. Working Smart 5
Less Is More 5
Rolling and Strumming. 6
Movement and Stillness. 6
Movement as a Palpation Tool. 7
When in Doubt, Ask the Body 8
Creating Your Palpatory Journal. 9
Exploring the Textural Differences of Structures. . 10
Skin. 10
Bone 10
Muscle 11
Tendon 13
Ligament 13
Fascia 14
Retinaculum 15
Artery and Vein. 16
Bursa 16
Nerve 17
Lymph Node 17
Learning Objectives 18

1 Navigating the Body 19

Orientation of the Body 20
Regions of the Body 20
Planes of Movement 21
Directions and Positions. 21
Movement Terminology 23
Movements of the Body 26
Spine and Thorax. 26
Neck 26
Ribs/Thorax 26
Scapula 27
Shoulder 27
Elbow and Forearm 28
Wrist 28
Thumb 29
Fingers 29
Mandible 29
Pelvis 30
Hip. 30
Knee 31
Ankle, Foot, and Toes. 31
Systems of the Body 32
The Skeletal System 32
The Muscular System. 35
The Fascial System 38
The Cardiovascular System. 40
The Nervous System. 42
The Lymphatic System. 43

2 Shoulder & Arm 45

Topographical Views. 46
Exploring the Skin and Fascia. 47
Bones of the Shoulder and Arm 48
Bony Landmarks of the Shoulder and Arm 49
The Scapula 49
The Humerus and Clavicle 50
Overview: Bony Landmark Trails 51
Trail 1—Along the Edges. 52
Spine of the Scapula 52
Medial Border. 52
Inferior Angle 53
Superior Angle 53
Lateral Border. 54
Infraglenoid Tubercle 54
Trail 2—In the Trenches 55
Infraspinous Fossa. 55
Supraspinous Fossa 55
Subscapular Fossa. 56
Trail 3—Springboard Ledge. 57
Acromion. 57
Clavicle. 57
Acromioclavicular and Sternoclavicular Joints 58
Coracoid Process. 59
Deltoid Tuberosity 59
Trail 4—Two Hills and a Valley 60
Greater and Lesser Tubercles, Intertubercular Groove. .60
Overview: Muscles of the Shoulder and Arm 61
Synergists—Muscles Working Together 63
Shoulder 63
Scapula 65

Muscles of the Shoulder and Arm 67
Deltoid 67
Trapezius 68
Latissimus Dorsi and Teres Major 71
Rotator Cuff Muscles 74
Rotator Cuff Tendons 79
Rhomboid Major and Minor 82
Levator Scapula 83
Serratus Anterior 86
Sternalis 88
Pectoralis Major 89
Pectoralis Minor 92
Subclavius 94
Biceps Brachii 95
Tendon of the Long Head of the Biceps Brachii 96
Triceps Brachii 97
Tendon of the Long Head of the Triceps Brachii 98
Coracobrachialis 99
Ligaments and Other Structures of the Shoulder and Arm 100
Axilla 100
Sternoclavicular Joint 101
Ligaments of the Shoulder 102
Glenohumeral Joint 103
Coracoclavicular Ligament 104
Coracoacromial Ligament 104
Subacromial Bursa 105
Axillary Lymph Nodes 105
Brachial Artery 106

3 Forearm & Hand 107

Topographical Views 108
Exploring the Skin and Fascia 109
Bones of the Forearm and Hand 110
Bony Landmarks of the Forearm and Hand 111
The Ulna and Radius 112
Overview: Bony Landmark Trails 113
Trail 1—Knob Hill 114
Olecranon Process and Fossa 114
Epicondyles of the Humerus 114
Supracondylar Ridges of the Humerus 115
Trail 2—The Razor's Edge 116
Shaft of the Ulna 116
Head of the Ulna 116
Styloid Process of the Ulna 116
Trail 3—Pivot Pass 117
Head of the Radius 117
Shaft of the Radius 117
Styloid Process of the Radius 118
Lister's Tubercle 118
Trail 4—Walking on Your Hands 119
Carpals 119
Pisiform 121
Triquetrum 121
Hamate 122
Scaphoid 123
Trapezium 123
Scaphoid and Trapezium Tubercles 124
Lunate and Capitate 125
Overview: Muscles of the Forearm and Hand . . . 127
Synergists—Muscles Working Together 130
Elbow 130
Forearm 130
Wrist 130
Hand and Fingers 131
Thumb 131
Muscles of the Forearm and Hand 132
Brachialis 132
Brachioradialis 133
Distinguishing between the Flexor and Extensor Groups of the Forearm 134
Extensors of the Wrist and Fingers 135
Anconeus 139
Extensor Indicis 139
Flexors of the Wrist and Fingers 140
Pronator Teres 146
Pronator Quadratus 147
Supinator 147
Overview: Muscles of the Thumb and Hand 149
Muscles of the Thumb and Hand 151
Long Muscles of the Thumb 151
Short Muscles of the Thumb 154
Lumbricals and Interossei 157
Hypothenar Eminence 159
Ligaments and Other Structures of the Forearm and Hand 160
Radial Collateral Ligament 160
Annular Ligament 161
Ulnar Collateral Ligament 161
Ulnar Nerve 162
Olecranon Bursa 162
Interosseous Membrane 162
Retinacula of the Wrist and Palmar Aponeurosis 163
Radial and Ulnar Arteries 164
Ligaments of the Wrist, Hand, and Fingers 165

4 Spine & Thorax 167

Topographical Views. 168
Exploring the Skin and Fascia. 169
Bones of the Spine and Thorax 170
Bony Landmarks of the Spine and Thorax 171
Atlas (C-1) 171
Axis (C-2). 171
Cervical 172
Thoracic. 172
Lumbar. 172
Additional Bony Landmarks 173
Overview: Bony Landmark Trails. 174
Trail 1—Midline Ridge 176
Spinous Processes of the Vertebrae 176
Trail 2—Crossing Paths 177
L-4 and Top of the Iliac Crest 177
T-12 and the Twelfth Rib 177
T-7 and Inferior Angle 178
T-2 and Superior Angle. 178
C-7 and Base of the Neck. 178
Trail 3—Nape Lane 179
Spinous Processes of the Cervicals. 179
Transverse Processes of the Cervicals 180
Cervical Lamina Groove 181
Trail 4—Buried Boulevard 182
Transverse Processes of the Thoracic and Lumbar Vertebrae 182
Lamina Groove of the Thoracic and Lumbar Vertebrae. 183
Trail 5—Breastbone Ridge 184
Sternum. 184
Trail 6—One Bumpy Road 185
Ribs and Costal Cartilage. 185
First Rib 186
Eleventh and Twelfth Ribs 187
Overview: Muscles of the Spine and Thorax . . . 188
Muscle Layers of the Posterior Neck. 191
Cross Sections of the Neck 192
Cross Sections of the Thorax 193
Synergists—Muscles Working Together 194
Vertebral Column. 194
Ribs/Thorax 195
Muscles of the Spine and Thorax. 196
Erector Spinae Group 196
Branches of the Erector Spinae Group 197
Transversospinalis Group. 200
Splenius Capitis and Cervicis 203
Suboccipitals 205
Quadratus Lumborum 207
Abdominals. 209
Diaphragm. 213
Intercostals 215
Serratus Posterior Superior 216
Serratus Posterior Inferior. 216
Intertransversarii 217
Interspinalis 217
Ligaments and Other Structures of the Spine and Thorax 218
Ligamentum Nuchae. 218
Supraspinous Ligament 219
Abdominal Aorta 219
Thoracolumbar Fascia 220
Craniovertebral Joints—Atlantooccipital and Atlantoaxial Joints 221
Intervertebral Joints 222
Costovertebral Joints 223
Sternocostal Joints 223

5 Head, Neck & Face 225

Topographical View. 226
Exploring the Skin and Fascia. 227
Bones and Bony Landmarks of the Head, Neck, and Face. 228
Overview: Bony Landmark Trails 230
Trail 1—Around the Globe. 231
Occiput. 231
Parietal Bones 232
Temporal Bone 233
Frontal Bone 234
Sphenoid Bone. 234
Facial Bones 234
Trail 2—Jaw Jaunt 235
Mandible 235
Trail 3—Horseshoe Trek 238
Trachea 238
Overview: Muscles of the Head, Neck, and Face . 240
Synergists—Muscles Working Together 242
Cervical Spine. 242
Mandible 243
Muscles of the Head, Neck, and Face 244
Sternocleidomastoid. 244
Scalenes 246
Masseter 250
Temporalis. 251

Suprahyoids and Digastric. 253
Infrahyoids 255
Platysma 257
Occipitofrontalis (Frontalis and Occipitalis). 258
Medial and Lateral Pterygoids 259
Longus Capitis and Longus Colli. 260
Overview: Muscles of Facial Expression 261
Muscles of the Mouth 263
Muscles of the Nasal Region 267
Muscles of the Eyes. 268
Muscles of the Scalp. 269
Other Structures of the Head, Neck, and Face . . 270
Common Carotid Artery. 271
Superficial Temporal Artery. 271
Facial Artery 271
Facial Nerve. 272
Vertebral Artery 272
Parotid Gland and Duct, Submandibular Gland. 272
Thyroid Gland. 273
Cervical Lymph Nodes 274
Brachial Plexus. 274

6 Pelvis & Thigh 275

Topographical Views. 276
Exploring the Skin and Fascia. 277
Bones of the Pelvis and Thigh. 278
Bony Landmarks of the Pelvis and Thigh 279
The Hip. 281
The Sacrum and Coccyx 282
The Femur 283
Overview: Bony Landmark Trails 284
Trail 1—Solo Pass 285
Anterior Superior Iliac Spine (ASIS) 285
Iliac Crest. 285
Posterior Superior Iliac Spine (PSIS). 286
Pubic Crest 286
Ischial Tuberosity. 287
Greater Trochanter of the Femur 287
Trail 2—Iliac Avenue 288
Anterior Superior Iliac Spine (ASIS) 288
Anterior Inferior Iliac Spine (AIIS) 288
Iliac Crest. 289
Iliac Fossa 289
Posterior Superior Iliac Spine (PSIS). 289
Trail 3—Tailbone Trail 290
Sacrum 290
Coccyx 291
Sacroiliac Joint. 291
Trail 4—Hip Hike 292
Greater Trochanter 292
Gluteal Tuberosity 292
Trail 5—The Underpass. 293
Umbilicus. 293
Pubic Crest and Tubercles 293
Superior Ramus of the Pubis. 294
Inferior Ramus of the Pubis and Ramus of the Ischium 294
Ischial Tuberosity. 295
Overview: Muscles of the Pelvis and Thigh. 296
Perineum and Pelvic Floor 300
Synergists—Muscles Working Together 302
Coxal. 302
Knee 305
Muscles of the Pelvis and Thigh 306
Quadriceps Femoris Group 306
Hamstrings 311
Gluteals 315
Adductor Group 319
Tensor Fasciae Latae and Iliotibial Tract 324
Sartorius 326
Tendons of the Posterior Knee 327
Lateral Rotators of the Hip. 328
Iliopsoas. 332
Ligaments and Other Structures of the Pelvis and Thigh 336
Ligaments of the Pelvis. 337
Ligaments of the Coxal Joint. 338
Inguinal Ligament 339
Femoral Artery, Nerve, and Vein 339
Inguinal Lymph Nodes 340
Sacrotuberous Ligament 340
Posterior Sacroiliac Ligaments. 340
Iliolumbar Ligament 341
Sciatic Nerve. 341
Trochanteric Bursa 342

7 Leg & Foot 343

Topographical Views. 344
Exploring the Skin and Fascia. 345
Bones of the Knee, Leg, and Foot. 346
The Tibia, Fibula, and Patella. 347
Bony Landmarks of the Knee and Leg. 348

Overview: Bony Landmark Trails 349
Trail 1—Landmark Trail. 350
Patella 350
Tibial Tuberosity and Shaft of the Tibia. 350
Head of the Fibula 351
Trail 2—Waddle Walk. 351
Tibial Plateaus 351
Pes Anserinus Attachment Site 352
Trail 3—Hills on Both Sides 352
Edges of Femoral Condyles 352
Epicondyles of the Femur. 353
Adductor Tubercle 353
Bones of the Ankle and Foot 354
Bony Landmarks of the Ankle and Foot 355
Overview: Bony Landmark Trails 356
Trail 1—The Back Road 357
Lateral and Medial Malleoli 357
Malleolar Grooves 357
Calcaneus 358
Talus 360
Trail 2—Little Piggies 361
Hallux 361
First Metatarsal 362
Second through Fifth Digits (Toes) 362
Second through Fifth Metatarsals 363
Trail 3—The Archway. 364
Medial, Middle, and Lateral Cuneiforms 364
Navicular 365
Cuboid 365
Overview: Muscles of the Leg and Foot. 366
Synergists—Muscles Working Together 369
Ankle. 369
Foot and Toes 370
Muscles of the Leg and Foot 371
Gastrocnemius and Soleus 371
Plantaris. 374
Popliteus 375
Fibularis Longus and Brevis. 376
Extensors of the Ankle and Toes. 378
Flexors of the Ankle and Toes 381
Overview: Muscles of the Foot 384
Muscles of the Foot 387
Other Muscles of the Foot 390
Ligaments and Other Structures of the Knee and Leg 392
Tibiofemoral Joint 392
Tibiofemoral and Tibiofibular Joints 393
Fibular and Tibial Collateral Ligaments. 394
Menisci of the Knee. 395
Bursae of the Knee 396
Popliteal Artery. 396
Common Fibular Nerve 397
Ligaments and Other Structures of the Ankle and Foot. 398
Talocrural Joint. 398
Talotarsal Joints and Ligaments of the Foot. 399
Ligaments of the Foot. 400
Deltoid Ligament 401
Plantar Calcaneonavicular (Spring) Ligament 401
Lateral Collateral Ligaments of the Ankle. 402
Retinacula of the Ankle. 403
Plantar Aponeurosis 404
Posterior Tibial Artery. 404
Dorsalis Pedis Artery. 405
Sesamoid Bones of First Metatarsal 405
Calcaneal Bursae. 405

Appendixes 407
Muscles of Facial Expression Attachment Sites 408
Synergists—Muscles Working Together 409
Glossary 413
Pronunciation and Etymology 415
Bibliography. 419
Index 421
About the Author and Illustrator 435
Bones: Quick Reference Index 440
Muscles of the Human Body: Quick Reference Index . . . . . Inside Back Cover