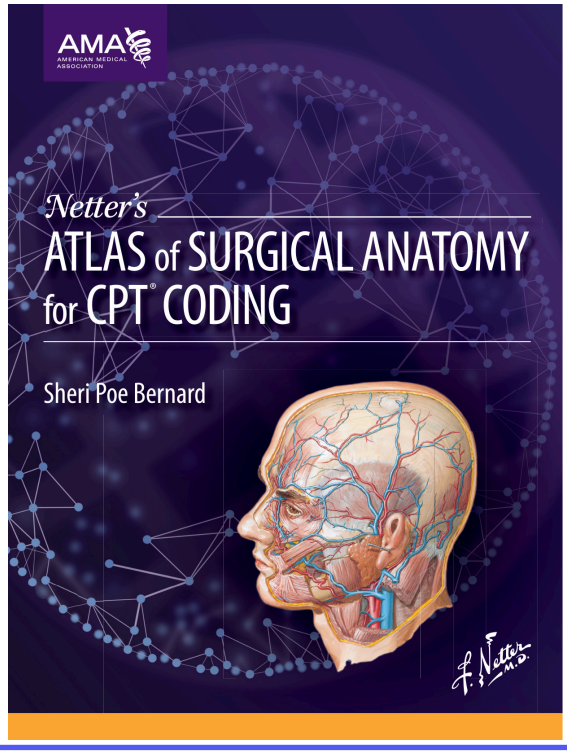


ebookbig.com

or scan the QR code to access the digital study portal.

Stomach . . . 231
Intestines (Except Rectum) . . . 236
Meckel's Diverticulum and the Mesentery . . . 243
Appendix . . . 244
Colon and Rectum . . . 244
Anus . . . 247
Liver . . . 254
Biliary Tract . . . 258
Pancreas . . . 260
Abdomen, Peritoneum, and Omentum . . . 262

CHAPTER 6 ◈ **Urinary System** . . . 273

Urinary System . . . 274
Kidney . . . 274
Ureter . . . 283
Bladder . . . 286
Urethra . . . 299

CHAPTER 7 ◈ **Male Genital System** . . . 307

Penis . . . 308
Testis . . . 316
Epididymis . . . 319
Tunica Vaginalis . . . 319
Scrotum . . . 321
Vas Deferens . . . 321
Spermatic Cord . . . 323
Seminal Vesicles . . . 323
Prostate . . . 323
Reproductive System Procedures . . . 327
Intersex Surgery . . . 327

CHAPTER 8 ◈ **Female Genital System** . . . 329

Vulva, Perineum, and Introitus . . . 330
Vagina . . . 333
Cervix Uteri . . . 340
Corpus Uteri . . . 341

Oviduct/Ovary . . . 347
Ovary . . . 348
In Vitro Fertilization . . . 350
Maternity Care and Delivery . . . 351
Antepartum and Fetal Invasive Services . . . 351
Excision . . . 354
Introduction . . . 354
Repair . . . 354
Vaginal Delivery, Antepartum and Postpartum Care . . . 357
Cesarean Delivery . . . 357
Delivery After Previous Cesarean Delivery . . . 357
Abortion . . . 362
Other Procedures . . . 362
Endocrine System . . . 362
Thyroid Gland . . . 362
Parathyroid, Thymus, Adrenal Glands, Pancreas, and Carotid Body . . . 364

CHAPTER 9 ◈ Nervous System . . . 369
Skull, Meninges, and Brain . . . 373
Spine and Spinal Cord . . . 395
Extracranial Nerves, Peripheral Nerves, and Autonomic Nervous System . . . 408

CHAPTER 10 ◈ Eye and Ocular Adnexa . . . 431
Eyeball . . . 432
Anterior Segment . . . 434
Posterior Segment . . . 440
Ocular Adnexa . . . 442
Conjunctiva . . . 446

CHAPTER 11 ◈ Auditory System . . . 451
External Ear . . . 452
Middle Ear . . . 453
Inner Ear . . . 456
Temporal Bone, Middle Fossa Approach . . . 457
Operating Microscope . . . 457

APPENDIX A ◈ Glossary 459

APPENDIX B ◈ Surgical Acronyms 503

APPENDIX C ◈ Procedural Eponyms 507

Subject Index 515

About Sheri Poe Bernard, CCS-P, CPC, COC

Sheri Poe Bernard, CCS-P, CPC, COC, is one of the nation's leading developers of medical coding curricula and referential material. With more than 20 years of experience in coding and reimbursement publishing, training, and test development, she is an expert communicator of coding concepts.

Bernard is currently a risk adjustment consultant in coding, training, and clinical documentation improvement, as well as a freelance writer. She is a sought-after public speaker on topics including coding, reimbursement, risk adjustment, and anatomy. She pioneered training labs in which medical coders learn anatomy using physiologically similar organs from farm animals. She served for 15 years as a coding content developer at the company now known as Optum360 and was instrumental in the development of the *Coders' Desk Reference*, Encoder Pro, and additive features of the Optum360 International Classification of Diseases and Healthcare Common Procedure Coding System Level II coding books. She was vice president of training and certification at the AAPC, where she implemented processes for content quality control and oversaw the rewrite and review of certification tests and curricula for three years. Before her employment at AAPC, Bernard served as a member of the AAPC National Advisory Board for eight years, six years as an officer. She worked for two years as a senior technical advisor for the Step-By-Step coding curriculum developed by Carol J. Buck, published by Elsevier, Inc.

Early in her career, Bernard spent 10 years as a daily news journalist and editor, including a stint as a medical reporter. Those years served to hone her research, writing, and editing skills in preparation for a career in training, education, and curriculum development for medical coding professionals.

About Frank H. Netter, MD

Frank H. Netter, MD, was an American surgeon and renowned medical illustrator. He was born in 1906 in New York City. He studied art at the Art Student's League and National Academy of Design before entering medical school at New York University, where he received his MD degree in 1931. During his student years, Netter's notebook sketches attracted the attention of the medical faculty and other physicians, allowing him to augment his income by illustrating articles and textbooks. He continued illustrating as a sideline after he established his medical practice in 1933. Ultimately, he gave up his practice in favor of a full-time commitment to art. During World War II, Netter served in the United States (US) Army and played a major role in illustrating training manuals used by the Armed Forces. After his services in the US Army during World War II, Netter began his long collaboration with the CIBA Pharmaceutical Company (now Novartis Pharmaceuticals). This 45-year partnership resulted in the production of the extraordinary collection of medical art so familiar to physicians and other medical professionals worldwide.

In 2005, Elsevier, Inc., purchased the Netter Collection and all publications from Icon Learning Systems. More than 50 publications that feature Netter's art are now available through Elsevier, Inc. Netter's works are among the finest examples of the use of illustration in the teaching of medical concepts. The 13-book *Netter Collection of Medical Illustrations*, which includes the greater part of the more than 20,000 paintings created by Netter, became and remains one of the most famous medical works ever published. The *Netter Atlas of Human Anatomy*, first published in 1989 and now in its Sixth Edition, presents a selection of anatomical paintings from the Netter Collection. Now translated into 11 languages, it is the anatomy atlas of choice among thousands of medical and health professions students the world over.

The Netter illustrations are appreciated not only for their aesthetic qualities but, more importantly, for their intellectual content. As Netter wrote in 1949, ". . . clarification of a subject is the aim and goal of illustration. No matter how beautifully painted, how delicately and subtly rendered a subject may be, it is of little value as a medical illustration if it does not serve to make clear some medical point." Netter's planning, conception, point of view, and approach are what inform his paintings and what makes them so intellectually valuable.

Frank H. Netter, physician and artist, died in 1991. Learn more about the *Netter Collection of Medical Illustrations* at www.netterimages.com.

Reviewers

The American Medical Association and the author would like to thank the following reviewers, who have graciously taken the time to review the illustrations and/or manuscript.

Bernard R. Blais, MD

Brian P. Foley, MD

Mark H. Hyman, MD, FACP, FAADEP

Randolph E. Soo-Hoo, MD, MPH, FACOEM

Karin VanMeter, PhD

Illustrations List

FIGURE A. Body Planes—3/4 View. xv
FIGURE B. Body Aspects—Side View xv
FIGURE C. Body Planes—Front View. xv
FIGURE 1-1. Excision of Lesion 5
FIGURE 1-2. Ingrown Toenail 6
FIGURE 1-3. Adjacent Tissue Transfer 9
FIGURE 1-4. Blepharoplasty. 13
FIGURE 1-5. Lund-Browder Diagram and Classification Method Table for Burn Estimations 15
FIGURE 1-6. Escharotomy 16
FIGURE 1-7. Breast 19
FIGURE 1-8. Puncture Aspiration 20
FIGURE 1- 9. Needle Core Biopsy 21
FIGURE 1-10. Nipple Reconstruction. 22
FIGURE 1-11. Tissue Expander 23
FIGURE 1-12. Flaps in Breast Reconstruction 24
FIGURE 2-1. Percutaneous Needle Biopsy 28
FIGURE 2-2. Carpal Tunnel Injection 29
FIGURE 2-3. Joint Arthrocentesis, Aspiration, or Injection 30
FIGURE 2-4. Application of Halo or Tongs 31
FIGURE 2-5. Replantation of the Forearm 33
FIGURE 2-6. Muscles of the Head 35
FIGURE 2-7. Temporomandibular Joint and Muscles. . 36
FIGURE 2-8. Lateral View of the Skull 38
FIGURE 2-9. Anterior View of the Skull. 39
FIGURE 2-10. Le Fort I Fracture 41
FIGURE 2-11. Le Fort III Fracture 42
FIGURE 2-12. Lateral View of Muscles of the Neck . . . 44
FIGURE 2-13. Ribcage Injuries 46
FIGURE 2-14. Posterior Thoracic Wall 47
FIGURE 2-15. Anatomy of the Spine 49
FIGURE 2-16. Posterior Approach to the Cervical Spine 51
FIGURE 2-17. Fractures of the Cervical Spine 52
FIGURE 2-18. Anterior Approach to the Cervical Spine 53
FIGURE 2-19. Atlas and Axis 55
FIGURE 2-20. Anterior Abdominal Wall 57
FIGURE 2-21. Shoulder Girdle 58
FIGURE 2-22. Muscles of the Shoulder 59
FIGURE 2-23. Rotator Cuff 61
FIGURE 2-24. Bones of the Shoulder. 62
FIGURE 2-25. Muscles of the Upper Arm 64
FIGURE 2-26. Ligaments of the Elbow 66
FIGURE 2-27. Bones of the Elbow 68
FIGURE 2-28. Muscles of the Forearm and Wrist 70
FIGURE 2-29. Flexor Tendons of the Wrist. 73
FIGURE 2-30. Carpal and Wrist Bones 75
FIGURE 2-31. Colles Fracture. 76
FIGURE 2-32. Deep Palmar Soft Tissue 78
FIGURE 2-33. Intrinsic Muscles of the Hand. 80
FIGURE 2-34. Ligaments of the Fingers 82
FIGURE 2-35. Flexor and Extensor Tendons of the Finger 83
FIGURE 2-36. Bones of the Wrist and Hand 85
FIGURE 2-37. Hip Joint 88
FIGURE 2-38. Muscles of the Hip. 89
FIGURE 2-39. Pelvic Fracture With No Pelvic Ring Disruption 91
FIGURE 2-40. Femur 93
FIGURE 2-41. Knee Joint 95
FIGURE 2-42. Interior of the Knee 96
FIGURE 2-43. Ligaments of the Knee 98
FIGURE 2-44. Fracture of the Patella. 100

FIGURE 2-45. Decompression Fasciotomy 102
FIGURE 2-46. Muscles of the Leg 104
FIGURE 2-47. Tibia and Fibula 106
FIGURE 2-48. Ligaments and Tendons of the Ankle and Foot 108
FIGURE 2-49. Soft Tissue of the Foot 110
FIGURE 2-50. Correction of Toe Deformities. 113
FIGURE 2-51A. Bones of the Foot 114
FIGURE 2-52. Amputation of the Foot 117
FIGURE 2-53. Velpeau Shoulder Strapping. 118
FIGURE 2-54. Arthroscopic Approach 120
FIGURE 2-55. Knee Arthroscopy 122
FIGURE 3-1. Nasal Examination and Polyps 127
FIGURE 3-2. The Nose. 128
FIGURE 3-3. The Paranasal Sinuses 130
FIGURE 3-4. The Larynx and Trachea 132
FIGURE 3-5. Radical Neck Dissection. 133
FIGURE 3-6. The Larynx 135
FIGURE 3-7. The Trachea and Pharynx 136
FIGURE 3-8. Tracheostomy 138
FIGURE 3-9. Bronchi 140
FIGURE 3-10. The Thoracic Cavity 142
FIGURE 3-11. Bronchopulmonary Segments 144
FIGURE 3-12. Chest Tube Placement. 146
FIGURE 3-13. Topography of the Lung 148
FIGURE 3-14. Lymph Nodes of the Lung 149
FIGURE 4-1. The Pericardium and the Heart 152
FIGURE 4-2. Implantable Pacing Transvenous Cardioverter-Defibrillator 154
FIGURE 4-3. Conduction System of the Heart 156
FIGURE 4-4. Path of Blood Through the Heart 158
FIGURE 4-5. The Great Vessels 159
FIGURE 4-6. Valves of the Heart 161
FIGURE 4-7. Coronary Arteries and Veins 163
FIGURE 4-8. Coronary Artery Bypass Graft. 164
FIGURE 4-9. Ventricular Septal Defects 166
FIGURE 4-10. Tetralogy of Fallot 167
FIGURE 4-11. Truncus Arteriosis and Transposition of the Great Vessels 169
FIGURE 4-12. Fetal and Newborn Circulation 170
FIGURE 4-13. Thoracic Aorta 172
FIGURE 4-14. Pulmonary Arteries and Veins. 173
FIGURE 4-15. Major Arteries and Pulse Points 176
FIGURE 4-16. Major Veins 177
FIGURE 4-17. Aortic Aneurysm. 179
FIGURE 4-18. Bypass Grafts 183
FIGURE 4-19. Venous Valves 185
FIGURE 4-20. Vascular Access 187
FIGURE 4-21. Catheter Placement 190
FIGURE 4-22. Hepatic Portal Vein and Tributaries . . . 193
FIGURE 4-23. Arteries to the Brain. 197
FIGURE 4-24. Superficial Veins of the Lower Extremity. 198
FIGURE 4-25. The Spleen. 200
FIGURE 4-26. The Lymphatic System 202
FIGURE 4-27. The Mediastinum 204
FIGURE 4-28. Abdominal Surface of the Diaphragm . 206
FIGURE 5-1. Mouth Features 210
FIGURE 5-2. The Oral Cavity 211
FIGURE 5-3. The Tongue. 213
FIGURE 5-4. Roof of the Mouth 215
FIGURE 5-5. The Salivary Glands 217
FIGURE 5-6. Opened Posterior View of the Pharynx . 219
FIGURE 5-7. Esophagus In Situ 222
FIGURE 5-8. Esophagograpy and Esophagoscopy . . 224
FIGURE 5-9. Stomach Anatomy and Esophagogastroduodenoscopy 226
FIGURE 5-10. Duodenum In Situ 227
FIGURE 5-11. Endoscopic Retrograde Cholangiopancreatography Imaging Studies 228
FIGURE 5-12. Nissen Fundoplication 230
FIGURE 5-13. The Stomach. 232
FIGURE 5-14. Abdominal Regions and Planes 233
FIGURE 5-15. Bariatric Options. 235
FIGURE 5-16. The Large Intestine 237
FIGURE 5-17. Gastroenteric Stomas 240
FIGURE 5-18. The Small Intestine 242
FIGURE 5-19. Anoscopy, Sigmoidoscopy, and Colonoscopy 246
FIGURE 5-20. The Rectum and Anal Canal. 248
FIGURE 5-21. Injection and Rubber Band Ligation . . . 250
FIGURE 5-22. Hemorrhoids 251
FIGURE 5-23. Surfaces and Bed of the Liver. 253

FIGURE 5-24. Liver Segments and Lobes 255
FIGURE 5-25. Laparoscopy 257
FIGURE 5-26. The Gallbladder and Extrahepatic Bile Ducts 259
FIGURE 5-27. The Pancreas 261
FIGURE 5-28. The Retroperitoneum 263
FIGURE 5-29. The Inguinal Canal 265
FIGURE 5-30. Inguinal Hernias 268
FIGURE 5-31. Omphalocele 269
FIGURE 5-32. The Greater Omentum and Abdominal Viscera 270
FIGURE 6-1. Kidney Structure 275
FIGURE 6-2. Kidney In Situ: Posterior View 276
FIGURE 6-3. Renal Biopsy 277
FIGURE 6-4. Kidney Transplantation 279
FIGURE 6-5. Renal Fusion 281
FIGURE 6-6. Extracorporeal Shock Wave Lithotripsy 282
FIGURE 6-7. The Ureters 284
FIGURE 6-8. Male and Female Bladder: Lateral View 287
FIGURE 6-9. Male and Female Bladder: Anterior View 288
FIGURE 6-10. Diverticula of the Bladder 289
FIGURE 6-11. Cystometrography 290
FIGURE 6-12. Exstrophy of Bladder 292
FIGURE 6-13. Urinary Fistulas 294
FIGURE 6-14. Bladder Tumor Approaches 295
FIGURE 6-15. Ureterocele 297
FIGURE 6-16. Transurethral Resection of Prostate . . 298
FIGURE 6-17. The Male Urethra 300
FIGURE 6-18. The Female Urethra 301
FIGURE 6-19. Urinary Extravasation 303
FIGURE 6-20. The Prostate 304
FIGURE 7-1. Penile Structures 309
FIGURE 7-2. Lateral View of the Penis 310
FIGURE 7-3. Foreskin Disorders 311
FIGURE 7-4. Longitudinal and Cross-Section of the Penis 312
FIGURE 7-5. Hypospadias and Chordee 314
FIGURE 7-6. The Scrotum and Spermatic Cord 315
FIGURE 7-7. The Testis, Epididymis, and Ductus Deferens 317
FIGURE 7-8. Descent of the Testes 318
FIGURE 7-9. Hydrocele and Spermatocele 320
FIGURE 7-10. Vasectomy 322
FIGURE 7-11. Approaches to Seminal Vesicles 324
FIGURE 7-12. The Prostate, Bladder, Seminal Vesicles, and Vas (Ductus) Deferens . . 325
FIGURE 7-13. Radical Prostatectomy 326
FIGURE 8-1. The Vulva, Perineum, and Introitus . . . 331
FIGURE 8-2. Dissection Exposing the Perineal Body 332
FIGURE 8-3. The Vagina and Other Internal Genitalia 334
FIGURE 8-4. Pessary Therapy 335
FIGURE 8-5. Rectocele, Enterocele 336
FIGURE 8-6. Cystocele, Urethrocele 338
FIGURE 8-7. Colposcopy 339
FIGURE 8-8. The Internal Female Genitalia: Sagittal View 340
FIGURE 8-9. The Uterus, Fallopian Tubes, and Ovaries 342
FIGURE 8-10. Uterine Leiomyomas 343
FIGURE 8-11. Hysteroscopy 346
FIGURE 8-12. The Fallopian Tube 347
FIGURE 8-13. Staging Laparotomy 349
FIGURE 8-14. Gamete/Zygote Intrafallopian Transfer 350
FIGURE 8-15. Amniocentesis 351
FIGURE 8-16. Fetal Contraction Stress Test 352
FIGURE 8-17. Fetal Nonstress Test 353
FIGURE 8-18. Ectopic Pregnancy 355
FIGURE 8-19. Cerclage 356
FIGURE 8-20. Normal Vaginal Birth 358
FIGURE 8-21. The Placenta 359
FIGURE 8-22. Cesarean Birth 360
FIGURE 8-23. The Thyroid and Parathyroid Glands . . 363
FIGURE 8-24. The Thymus 365
FIGURE 8-25. The Pancreas 366
FIGURE 8-26. The Adrenal Glands 367
FIGURE 9-1. Cerebrum In Situ 370
FIGURE 9-2. The Brain Stem 371
FIGURE 9-3. Ventricles of the Brain 372
FIGURE 9-4. Meninges of the Brain and Spinal Cord 374